



Dr. SHOHEI IKEDA COUNTRY JAPAN

- D.D.S., PhD.: IKEDA DENTAL OFFICE – Chief Dr.
- Showa University, Department of Oral Radiology, Part-time lecturer
- Japanese Society of Oral Implantology, Specialist

SUBJECT - Delay Loading with Severe Chronic Apical Periodontitis

CASE DESCRIPTION

- 24 years, Female
- Patient Bone Quality: D2
- 36- Severe chronic apical periodontitis
- Used Implant Size Anker SBII $\Phi 4.0 \times 13\text{mm}$ with Delay Loading



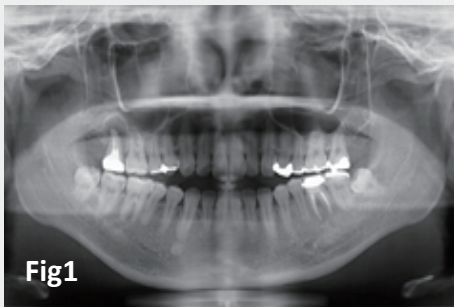

2016.4.9
Panoramic X-ray



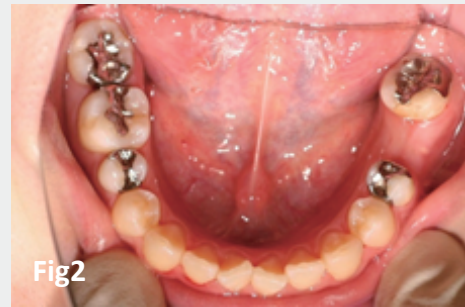

2018.1.21
Intra Oral picture- Occlusal View



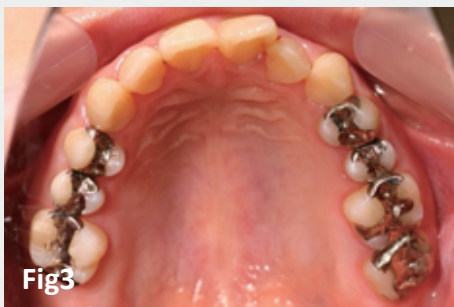

2018.1.21
Intra Oral picture- Occlusal View



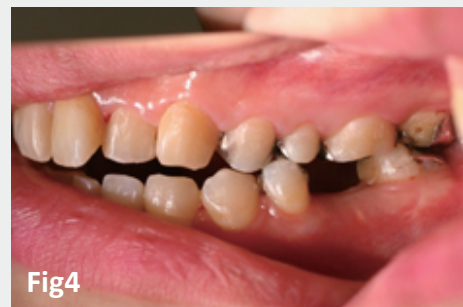

2018.1.21
Intra Oral picture- Buccal Side



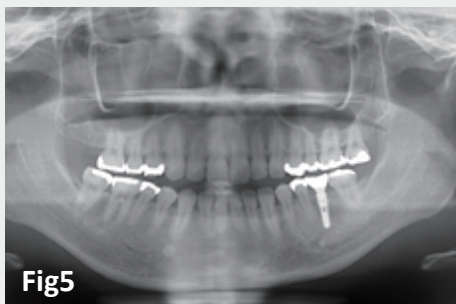

2018.6.1
Panoramic X-ray after Implantation



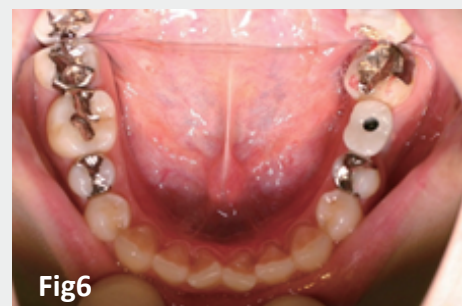

2018.6.1 Intra Oral picture
Occlusal View with Denture